ISSN 0001-6012/2016/58/2/69-73 Acta Médica Costarricense,© 2016 Colegio de Médicos y Cirujanos de Costa Rica

Original

Ovarian lesions in pediatrics age. Retrospective study of 10 years

Isela Aguilar-Hernández¹, Aleida Velásquez-Calderón² y María del Rocío Hernández-Cordero³

Abstract

Justification: Ovarian lesions in children have not been very studied in Costa Rica, this study will allow a better understanding of the characteristics of them in the country, improving their treatment. Comparing the data obtained with the results of similar studies worldwide, Costa Rica will have better information to treat new cases and be updated internationally.

Methods: The research is based on observation and description of data found in the files of the girls who were treated at the "Dr. Max Peralta Jiménez" Hospital in Cartago, for ovarian lesions in the period from 2003 to 2013 and subsequent comparison with international studies.

Results: The most frequent ages of diagnosis include girls from 10-12 years old (61.5%). The most common clinical manifestation was abdominal pain with a 53.8%. Non-neoplastic ovarian lesions showed a 58.8% compared to neoplastic lesions with 41.1%, with 87.8% of these classified as 70 *Acta méd costarric Vol* 58 (2), abril-junio 2016 histologically benign and only 14.29% as malignant lesions. Simple cyst was the most prevalent nonneoplastic histopathological finding, covering 70.0%. Laparotomy was the most common surgical method of management with 76.9%, and the most used technique corresponds to the salpingooophorectomy with 41.1% of cases.

Conclusions: The average age of presentation of ovarian lesions was 9.5 years. The most common initial clinical manifestation corresponded to abdominal pain. Non-neoplastic lesions were the most prevalent and of these, simple cysts were the most common finding. The prefered surgical method was laparotomy and the most widely used technique was the salpingo-oophorectomy.

Keywords: ovarian lesions, pediatrics, management techniques.

Date received: August 24, 2015 Date approved: February 4, 2016

Work performed in the "Dr. Maximiliano Peralta Jiménez" Hospital.

Affiliation of authors: 1South Alajuela Health Area/ "Dr. Marcial Fallas Diaz" CAIS. 2Department of Oncology, "Dr. Rafael Angel Calderon Guardia" Hospital. 3General-Pediatric Surgery Department, "Dr. Maximiliano Peralta Jiménez" Hospital.

Abbreviations: MPH, "Dr. Maximiliano Peralta Jimenez"; TVB, transvaginal bleeding; US, ultrasound.

oxtimes iseaghe91@gmail.com

The purpose of this article is to understand the behavior of ovarian lesions in pediatric patients in Costa Rica, to improve their management and compare the results with other countries.

Ovarian masses, whether cystic, solid, or both, are a pathology considered rare in pediatric age and although its actual incidence is unknown, it is estimated that

it occurs in about 2.6 for every 100 000 girls per year.¹ 8.0% of abdominal tumors in children are due to ovarian tumors.²

Simple cysts and teratomas are the most common lesions, mostly benign.³ Ovarian masses can be divided into non-neoplastic lesions and neoplastic lesions. The ovarian tumors of malignant nature are rare in pediatric age, accounting for 2.0

to 10.0% of ovarian masses that occur in this population.⁴ Of these lesions, tumors derived from germ cells are the most common, ranging between 47.3 and 87.7%.⁵

Clinically, benign and malignant lesions are indistinguishable, also they may be asymptomatic and, therefore, diagnosed in routine tests.⁶ These lesions can have multiple presentations.⁷

Symptoms are usually insidious, and the tumor has reached a large size when diagnosed. Sometimes the discovery of these is when the patient undergoes a surgical procedure for presenting symptoms consistent with appendicitis,⁷ or by an ultrasound performed for another reason.

The main clinical manifestation is, with or without abdominal pain, pelvic or abdominal mass, which can be acute or chronic, as ovarian torsion occurs or not.⁸

As a group, these lesions occur in a spectrum ranging from functional cysts (non-neoplastic) ovarian torsion, and from neoplasia with a range of pathology going from a high level of malignancy, to benign tumors and cysts.

The course of action in the presence of an ovarian tumor depends on the type lesion and age of the child. The infants with suspected ovarian tumor should be referred to a specialized oncologic center, for further study.⁶

Ovarian pathology can be approached in different ways: laparotomy, laparoscopy and vaginal route.9

The best operation for pediatric malignant ovarian tumors is still controversial. In general, a surgical operation with fertility preservation (unilateral salpingo-oophorectomy) is recommended.

Methods

A non-experimental study was conducted, a retrospective longitudinal type and descriptive subtype, with an observational range, comprising a quantitative approach. Records of the girls were studied that were treated for ovarian lesions at the Max Peralta Jiménez Hospital, in the period of 2003-2013.

For data analysis a MS Excel program was used in its latest available version. It met all the requirements and was approved by the Local Committee of Bioethics of the MPH.

According to the Statistics Department of the Hospital, it had 16 diagnosed cases with the disease

under study; because of the informed consent for the review of records it was unobtainable in 2 cases, a total of 14 cases were reviewed, of which 13 were used in the investigation, since it did not meet the inclusion criteria. The study was conducted with data from 17 ovarian lesions, because one of the girls had 3 different lesions in the same ovary and two girls presented with bilateral involvement.

Results

The diagnosis was made in 8 girls (61.5%) in the range of 10 to 12 years, 4 infants (30.7%) between 0 and 9 years old and only one patient (7.6%) was diagnosed in prenatal age. The average age of diagnosis was 9.15 years.

The most frequently observed clinical manifestation was abdominal pain in 7 girls (53.8%); in 3 patients (23.0%) diagnosis was made by ultrasound, and vomiting manifested in 2 patients (15.3%), as well as the presence of a palpable mass; the transvaginal bleeding (TVB) was found as the main diagnosis manifestation in only one patient (7.9%).

Regarding the laterality, the right ovary was the most affected, covering 61.5% (n=8), followed by the left side in 23.0% (n = 3) and the bilateral involvement in 15, 3% (n=2).

In the prenatal age, the only patient studied obtained diagnosis by ultrasonographic finding. Of the 4 cases between 0 and 9 years, 3 (75.0%) they were manifested by abdominal pain and 1 (25.0%) through a finding by US; in the age group between 10 and 12 years, the most frequent manifestation was the presence of abdominal pain in 4 (50.0%) girls, followed by vomiting 2 (25.0%) and palpable mass in the same number of patients; the presence of TVB was clear in one of the girls (12.5%), and the diagnosis was made by ultrasonographic study (12.5%).

Of the lesions, 58.8% (n = 10) included non-neoplastic lesions, and 41.1% (n = 7), neoplastic lesions.

The most common condition was of benign origin, with 6 reported cases (87.7%), while its malignant counterpart was documented only in one case (14.2%).

Of the 10 non-neoplastic ovarian lesions, simple cyst was the most common type, comprising 70.0% (n=7), whereas the presence of hemorrhagic cyst, of inclusion and of corpus luteum, was reported only one case each (10.0%).

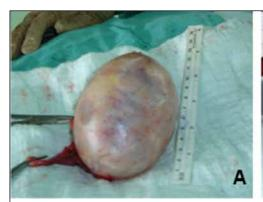

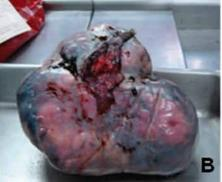

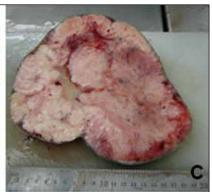

Figure 1: A. Mature cystic teratoma 12 cm long, extracted from a 9 year old girl, who presented abdominal pain in the left iliac fossa, of a month of evolution. B-C. Pure dysgerminoma, of 30 x 20cm, weighing 2kg, present in a 12 year old girl, identified as a palpable abdominal mass on physical examination

The simple cyst was the most frequent benign histology in 43.7% of benign lesions (n = 7), followed by the mature cystic teratoma in 37.5% (n = 6); hemorrhagic cysts, inclusion and corpus luteum, were reported in one case (6.2%) each. The only malignant lesion was a dysgerminoma (Figure 1).

Clinical manifestations in non-neoplastic lesions were distributed as follows: abdominal pain in 5 patients (50.0%) patients, vomiting in 2 (20.0%), as well as the ultrasonographic finding and the transvaginal bleeding manifested in one of the patients (10.0%).

In benign tumors, the most common clinical manifestation was abdominal pain in 50.0% (n = 3), the other symptoms and ultrasonographic finding in one case each, with 16.6%.

The only malignant lesion was diagnosed by the presence of a palpable mass.

The surgical method that was performed for the management of ovarian pathology in the girls was a

Table 1. Average age of involvement of ovarian lesions			
Study	Range of ages	Average age of involvement	
Aguilar, Velásquez, Hernández (2013)	Prenatal – 12 years old	9,15 years old	
Schulin-Zeuthen et al. (2006) ¹⁰	0 – 19 years old	13,8 years old	
Cass et al. (2001) ¹	2 – 20 years old	9,8 years old	
Shih-Ming Chu <i>et al</i> . (2010) ⁷	2 days – 17 years old	9,8 years old	
Spinelli <i>et al</i> . (2012) ⁴	2 months – 18 years old	13,7 years old	

laparotomy, in 76.9% (n = 10) of the interventions; the laparoscopic approach was used twice (15.3%), and for one of the girls (9.6%) both approaches were made. Despite these results, in recent years in a hospital it has been implemented the laparoscopic surgical method of choice for these patients.

The most commonly used surgical technique was salpingo-oophorectomy in 41.1% (n=7), followed by the total oophorectomy in 29.4% (n = 5), partial oophorectomy with 17.6% (n = 3) and finally, the fenestration and cyst aspiration, performed in two lesions, with 11.7%.

Discussion

In all studies, the mean age of involvement is very similar, ranging between 9 and 13 years (Table 1).

Abdominal pain is the manifestation most frequently found in all studies, appearing between 48.6% and 86.0%

Table 2. Benign vs malignant ovarian neoplasms		
Study	Benign / malignant	
Aguilar, Velásquez, Hernández (2013)	Benign: 88,7% (n=6) Malignant: 14,2% (n=1)	
Cass et al. (2001) ¹	Benign: 91,2% (n=93) Malignant: 8,8% (n=9)	
Schulin-Zeuthen et al. (2006) ¹⁰	Benign: 86,9% Malignant: 13,1%	
Shih-Ming Chu et al. (2010) ⁷	Benign: 81,0% (n=30) Malignant: 19,0% (n=7)	
Oltmann <i>et al</i> . (2010) ¹²	Benign: 89,0% (n=378) Malignant: 11,0% (n=46)	
KumarBhattacharyya et al. (2013) ¹³	Benign: 77,4% (n=117) Malignant: 22,6% (n=34)	

Table 3. Frequent non-neoplastic and benign neoplastic ovarian lesion			
Study	Non-neoplastic lesions	Benign neoplastic lesions	
Aguilar, Velásquez, Hernández (2013)	Simple cyst: 70,0% (n=7) Hemorrhagic cyst: 10,0% (n=1) Inclusion cyst: 10,0% (n=1) Corpus luteum cyst: 10,0% (n=1)	Mature cystic teratoma: 100,0% (n=6)	
Schulin-Zeuthen et al. (2006) ¹⁰	Functional cyst: 71,7%	Mature teratoma: 31,1%	
Shih-Ming Chu <i>et al</i> . (2010) ⁷	Simple cyst: 30,0% (n=9)	Benign cystic teratoma: 53,3% (n=16)	
KumarBhattacharyya <i>et al</i> . (2013) ¹³	Corpus luteum cyst and of inclusion: 69,2% (n=81)		
Spinelli <i>et al.</i> (2012)⁴	Simple cyst: 54,1%% (n=33) Hemorrhagic cyst: 45,9 % (n=28)	Mature teratoma: 30,8% (n=36)	

of lesions,4-10 followed by the identification of a palpable mass in the 8.3 to 27.0% of cases.⁴⁻¹⁰ It is worth mentioning the relationship between clinical manifestation and the result of the histopathological finding of the lesions, in terms of its characteristics of benignity or malignancy, where the abdominal pain was found widely associated with benign lesions, while the presence of a palpable mass was the clinical finding in the only patient with a lesion of malignant histopathologic characteristics.

Non-neoplastic ovarian lesions show a slight predominance over neoplastic lesions. 1-4-11

There is a significant prevalence of benign ovarian lesions compared with those that manifest a histology compatible with malignancy (Table 2).

Table 4. Surgical technique used in ovarian lesions		
Study	Surgical technique used	
Aguilar, Velásquez, Hernández (2013)	Salpingo-oophorectomy: 44,1% (n=7)	
	Total oophorectomy: 29,4% (n=5)	
	Cystectomy: 17,6% (n=3)	
	Fenestration y aspiration of cyst: 11,7% (n=2)	
	Appendectomy: 17,6% (n=3)	
Shih-Ming Chu et al. (2010) ⁷	Salpingo-oophorectomy: 59,4% (n=22)	
	Oophorectomy: 21,6% (n=8)	
	Cystectomy: 8,1% (n=3)	
	Aspiration: 5,4% (n=2)	
	Only biopsy: 5,4% (n=2)	
	Appendectomy: 32,4% (n=12)	

Regarding non-neoplastic lesions, a predominance of simple cysts was observed, and the superiority of teratoma in neoplastic lesions with benign character (Table 3).

Laparotomy surgery represents the largest number of interventions, occurring in 67.0% to 79.9% of interventions,⁴⁻⁷ however, now the use of laparoscopy is taking dominion in regards to the management of the ovarian lesions in pediatric patients.

The salpingo-oophorectomy is the most widely surgical technique used for the management of ovarian lesions in this population (Table 4).

References

- Cass DL, Hawkins E, Brandt ML, Chintagumpala M, Bloss RL, Milewicz AL, et al. Surgery for ovarian masses in infants, children, and adolescents: 102 Consecutive Patients Treated in a 15-Year Period. J Pediatr Surg. 2001;36:693-699.
- Kumar BN, De A BP, Mongal S, Chakraborty S, Bandopadhyah R. Ovarian tumors in pediatric age group – A clinicopathologic study of 10 years cases in West Bengal India. Indian J Med Paediatr Oncol. 2010;31:54-57.
- Karpelowsky JS, La Hei ER, Matthews K. Laparoscopic resection of benign ovarian tummours in children with gonadal preservation. Pediatr Surg Int. 2009;25:251-254.
- Spinelli C, Pucci V, Buti I, Liserre J, Messineo A, Bianco F, Ugolini C. The role of tumor markers in the surgical approach of ovarian masses in pediatric Age: A 10-year study and a literature review. Ann Surg Oncol. 2012;19:1766-1773.

Ovarian lesions in pediatrics/ Aguilar-Hernández et al

- Vaysse C, Delsol M, Carfagna L, Bouali O, Combelles S, Lemasson F, et al. Ovarian germ cell tumors in children. Management survival and ovarian prognosis. A report of 75 cases. J Pediatr Surg. 2010;45:1484-1490.
- Carvalho M, Sucesso MB, Ferreira AM, Norton L, Estevinho N. Patologia ovárica num centro oncológico pediátrico. Nascer e Crescer. 2011;20:69-72.
- 7. Shih-Ming C, Yung-Ching M, Hsun-Chin C, Jin-Yao L, Jeng-Chang C, Chao- Ping Y, *et al.* Ovarian Tumors in the Pediatric Age Group: 37 Cases Treated over An 8-year Period. Chang Gung Med J. 2010;33:152-156.
- 8. Quero A, Estrada R, Tenorio H, Álvarez RM. Tumor de células germinales de ovario: Características clínicas y resultados del tratamiento. Red de Revistas Científicas de América Latina y el Caribe, España y Portugal. 2007;75:81-85.

- 9. Dietrich SC, Gehrich A, Bakaya S. Surgical exposure and anatomy. Surg Clin North Am 2008;88:223-243.
- Schulin-Zeuthen CP. Tumores anexiales en niñas y adolescentes: experiencia del Hospital Clínico de la Universidad Católica de Chile 1991-2003. Rev Chil Obstet Ginecol. 2006;71:174-183.
- Morowitz M, Huff D, Von Allmen D. Epithelial ovarian tumors in children: a retrospective analysis. J Pediatr Surg. 2003;38:331-335.
- 12. Oltman SC, García N, Barber R, Huang R, Hicks B, Fischer A. Can we preoperatively risk stratify ovarian masses for malignancy?. J Pediatr Surg. 2010;45:130-134.
- Kumar N, De A BP, Mongal S, Chakraborty S, Bandopadhyah R. Ovarian tumors in pediatric age group A clinicopathologic study of 10 years cases in West Bengal India. Indian J Med Paediatr Oncol. 2010;31:54-57